HIP / THIGH / PELVIS

Normal Hip and Thigh Anatomy:
Lateral View



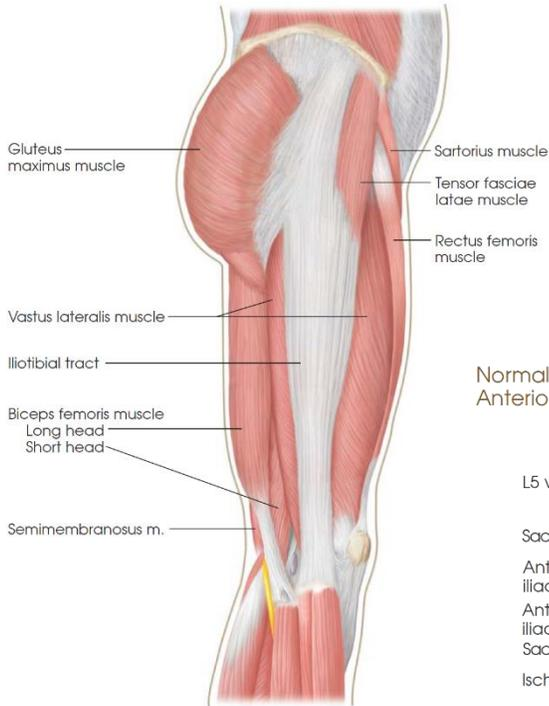

Diagnosis: _____

Notes:

Normal Hip Anatomy:
Anterior View



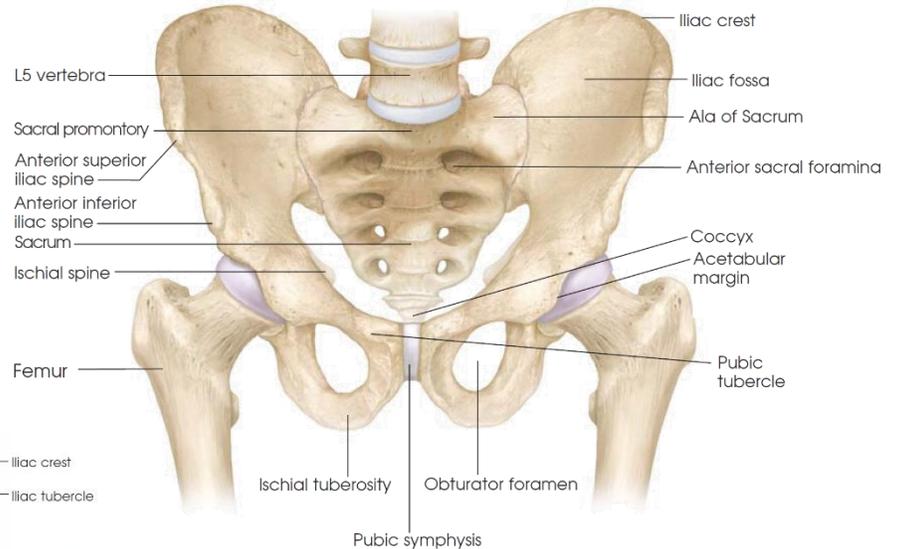

Normal Pelvis Anatomy:
Lateral View



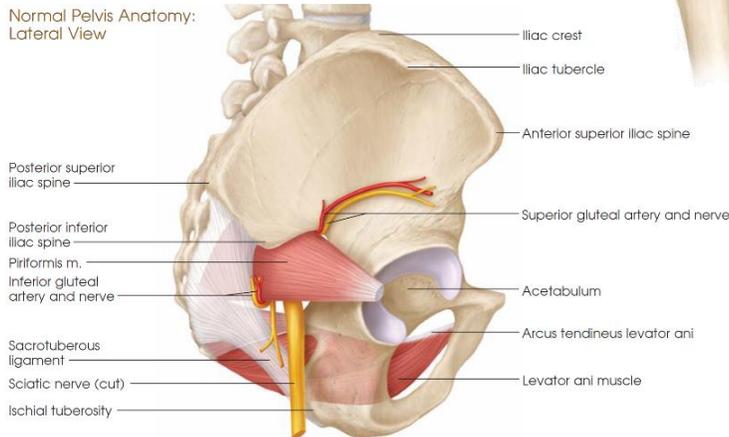

©2010 Lippincott Williams & Wilkins | Wolters Kluwer Health

Modify Activity/Observe	Physical Therapy	Medication	Injection	Bracing DME	Advanced Imaging	Further Work-up/Referral	Surgery
-------------------------	------------------	------------	-----------	-------------	------------------	--------------------------	---------