KNEE

Normal Patella and Knee Anatomy: Anterior View



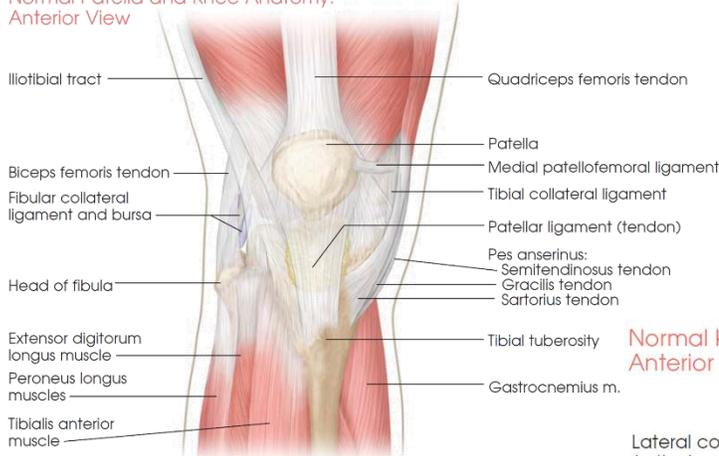

Diagnosis: _____

Notes:

Normal Knee Anatomy: Anterior View



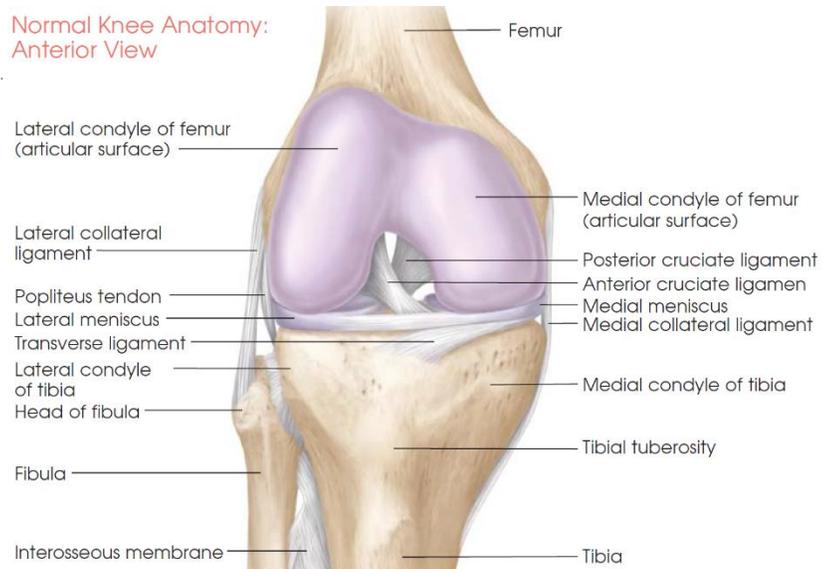

Normal Patella Anatomy: Sunrise View



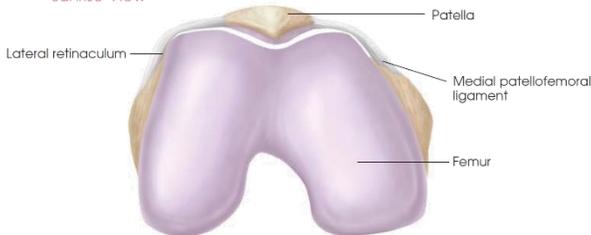

Normal Meniscus Anatomy: Superior View



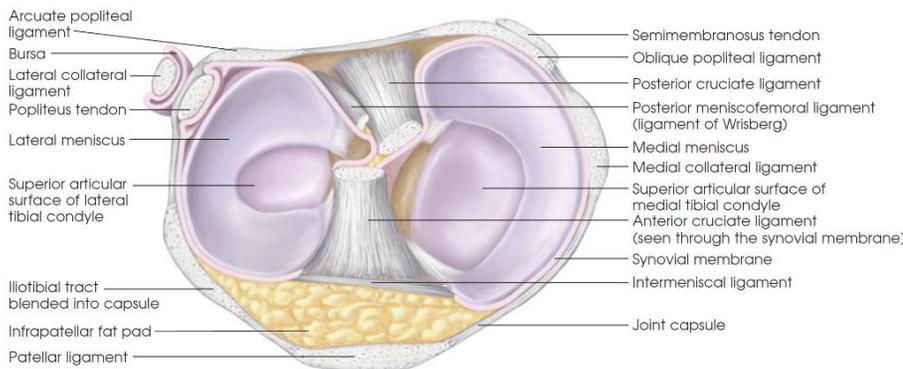

©2010 Lippincott Williams & Wilkins | Wolters Kluwer Health

Modify Activity/Observe	Physical Therapy	Medication	Injection	Bracing DME	Advanced Imaging	Further Work-up/Referral	Surgery
-------------------------	------------------	------------	-----------	-------------	------------------	--------------------------	---------