## SHOULDER

Normal Shoulder Anatomy:  
 Anterior View

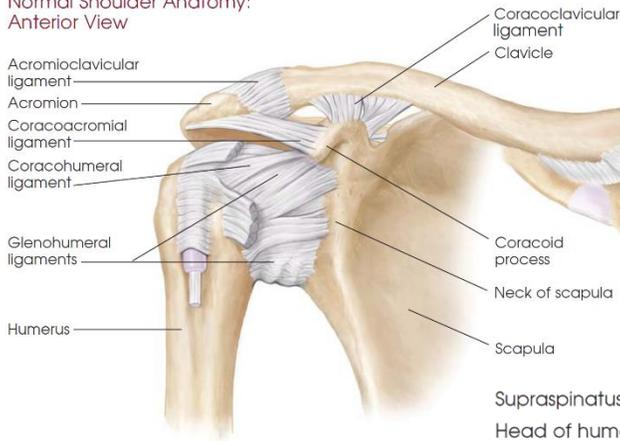

**Diagnosis:** \_\_\_\_\_

**Notes:**



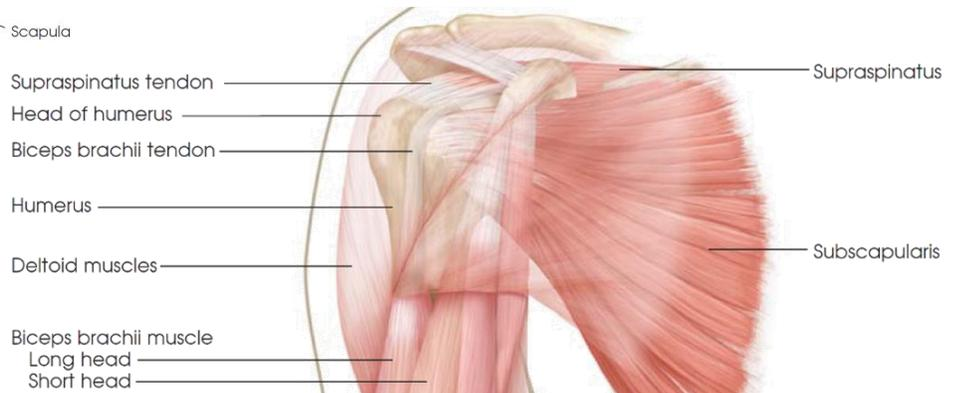

Normal Shoulder Anatomy:  
 Socket View



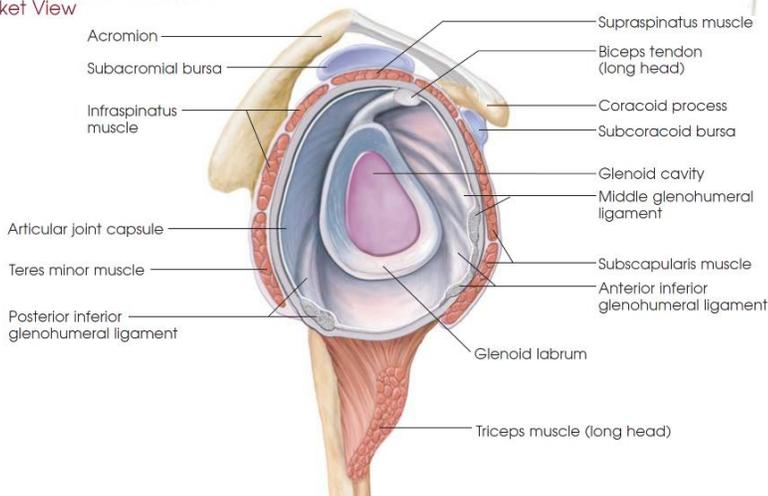

©2010 Lippincott Williams & Wilkins | Wolters Kluwer Health

Modify Activity/ Observe	Physical Therapy	Medication	Injection	Bracing DME	Advanced Imaging	Further Work-up/ Referral	Surgery
-----------------------------	------------------	------------	-----------	----------------	------------------	------------------------------	---------